

DISCUSSION CASE



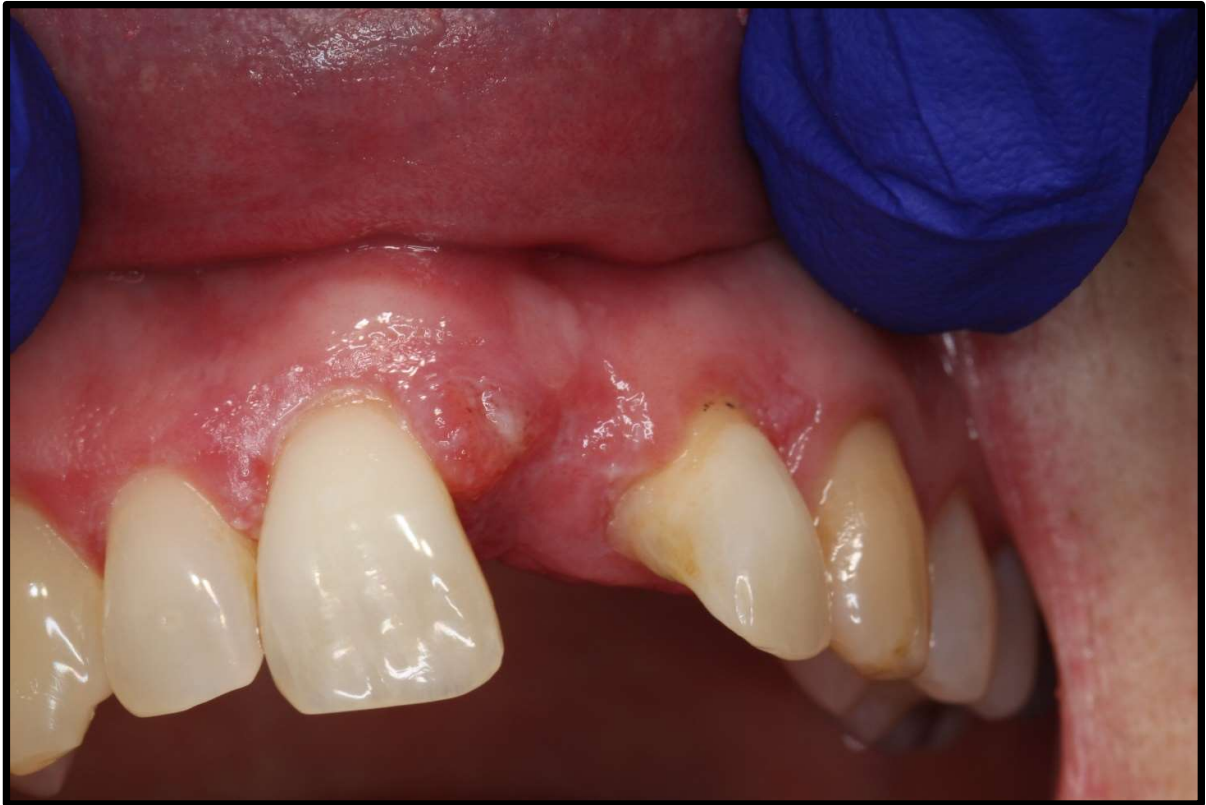

Case description:

58 year old Female with a 2-year history of oral lichen planus presents with a troublesome gingival lesion in the 21 region. She wears a removable partial denture. Her medical Hx is significant for hypertension. She is a non-smoker and reported "social" alcohol use.

Activity:

1. Identify the pathosis and describe the clinical features
2. What is the differential diagnosis?
3. What are the relevant clinical investigations?
4. What is the diagnosis?
5. How would you manage this patient?