

Panoramic Radiographic Anatomy

Interactive Lecture

Dr May Lam

Instructions for this Interactive Lecture

1. Label the anatomical structures outlined in the following panoramic radiographs.
2. Answers will be provided on LMS with Lecture 9.

Case 1 - Identify the Teeth using FDI numbers



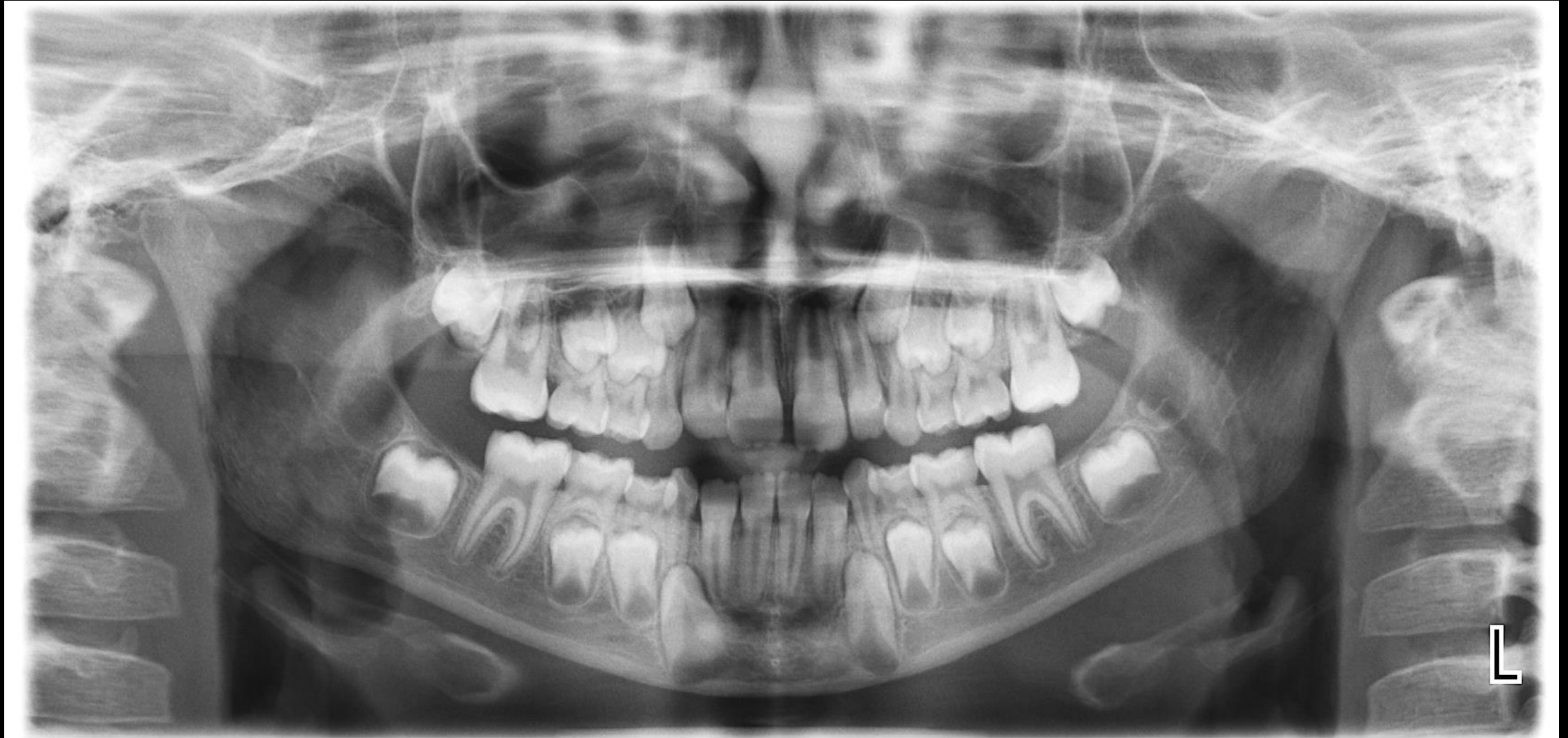

Case 2 - Identify the Teeth using FDI numbers



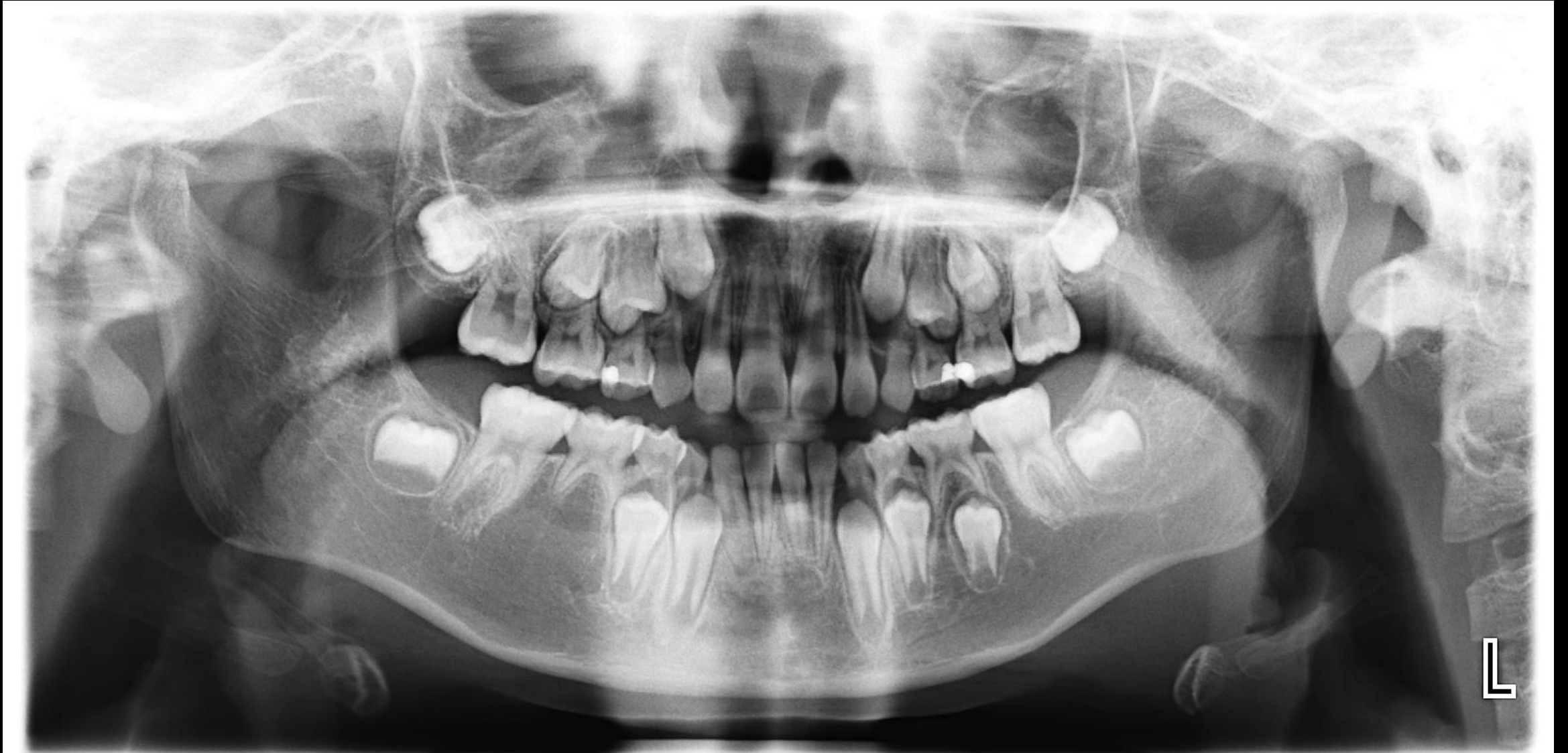

Case 3 – Regions of the Mandible



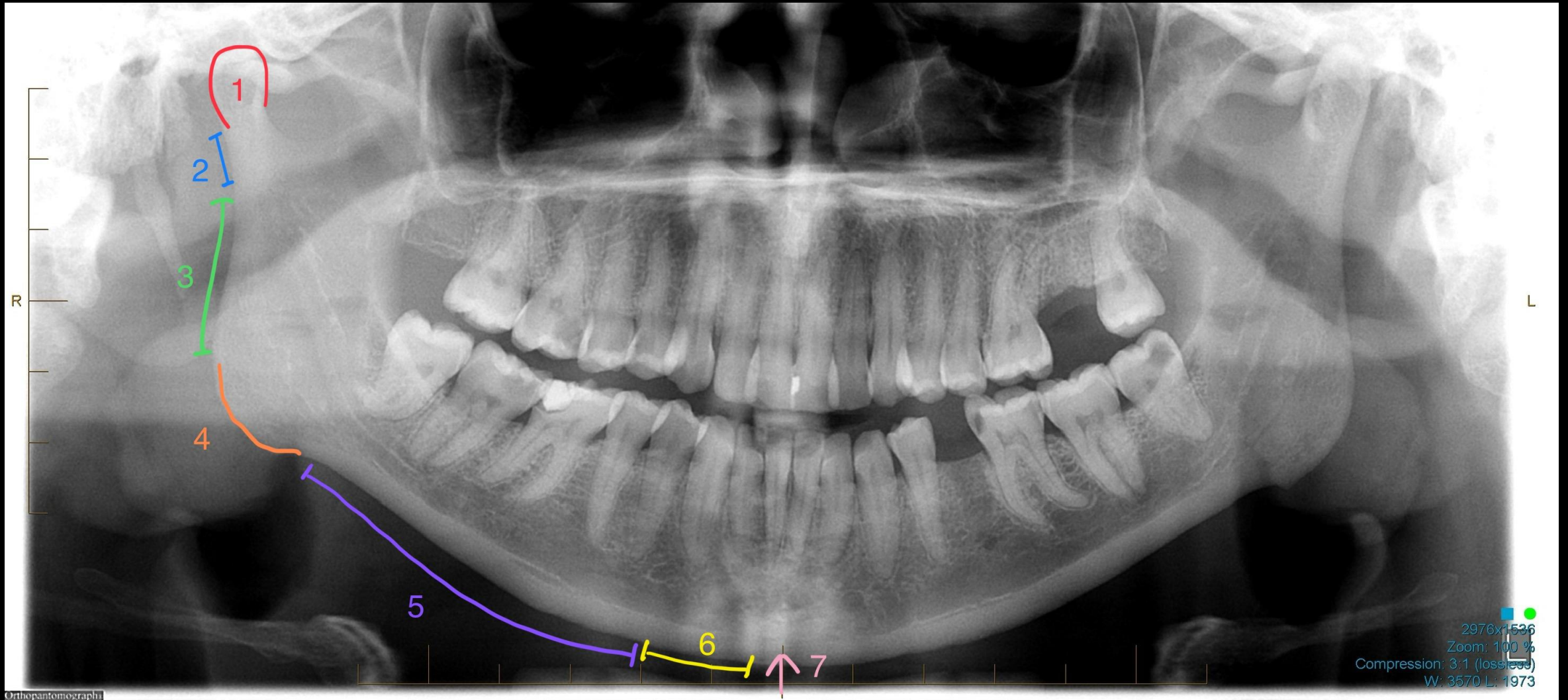

Case 4 – Mandibular Anatomy



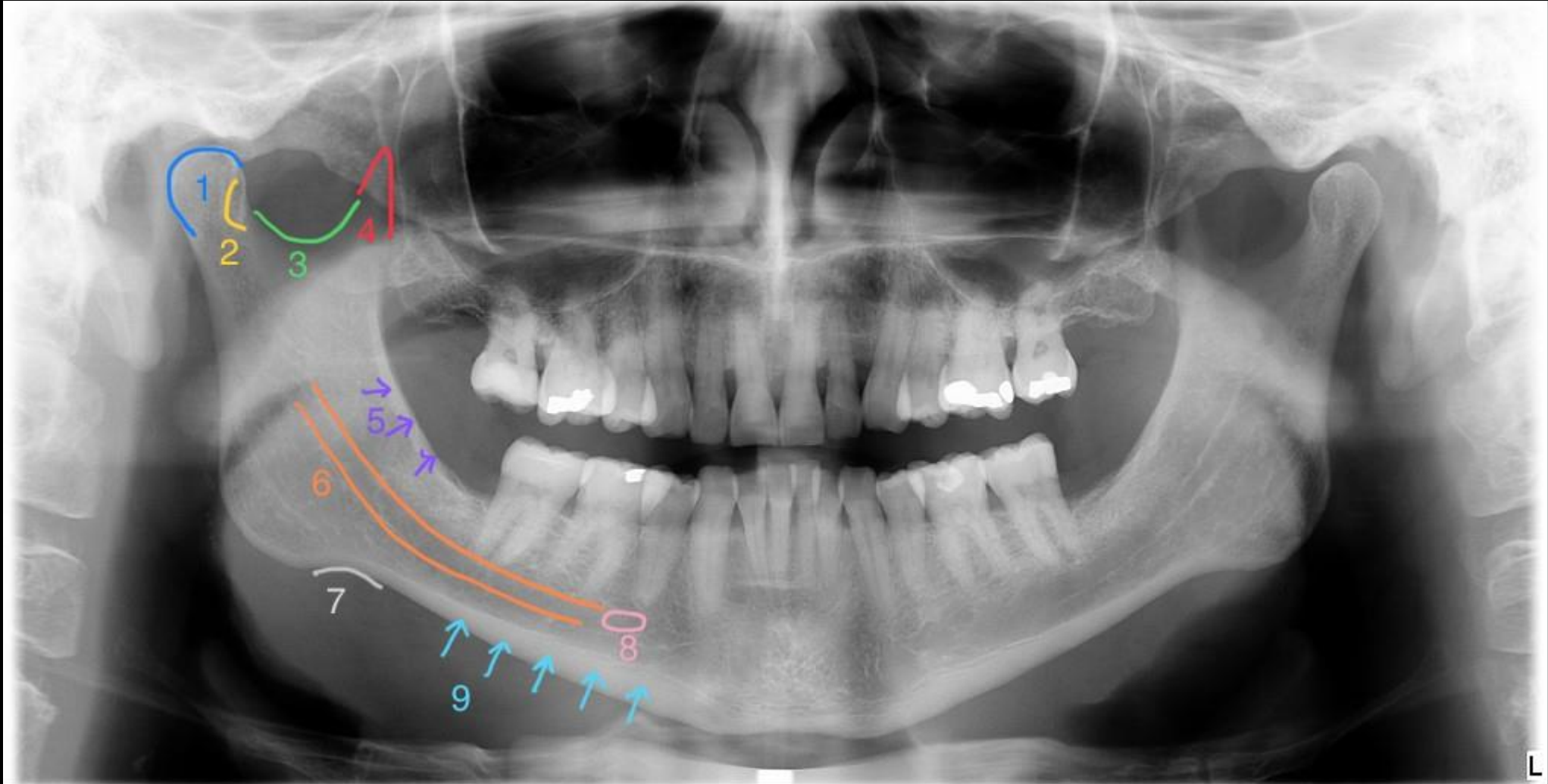

Case 5a – Midface Structures



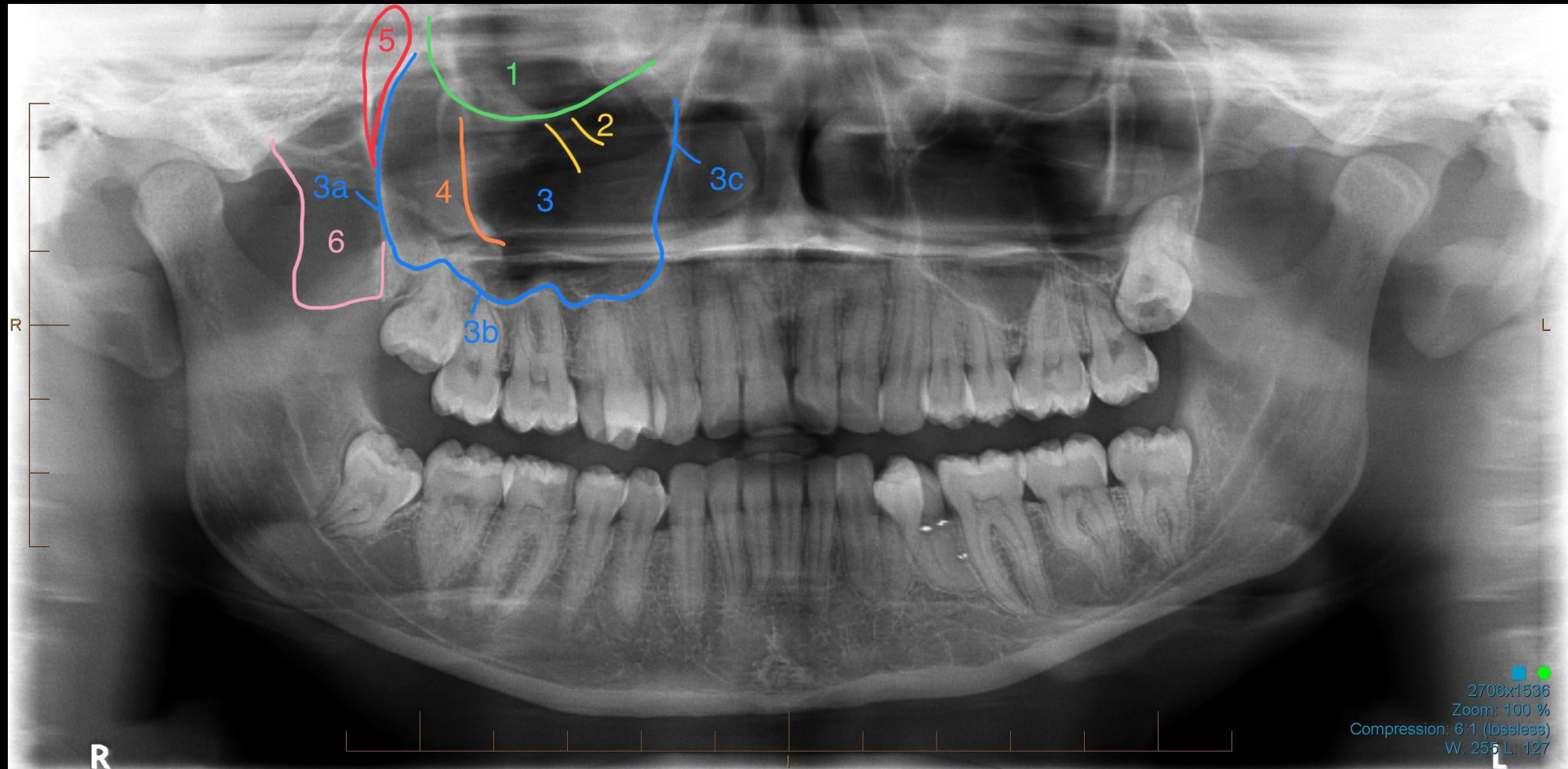

Case 5b – Midface Structures



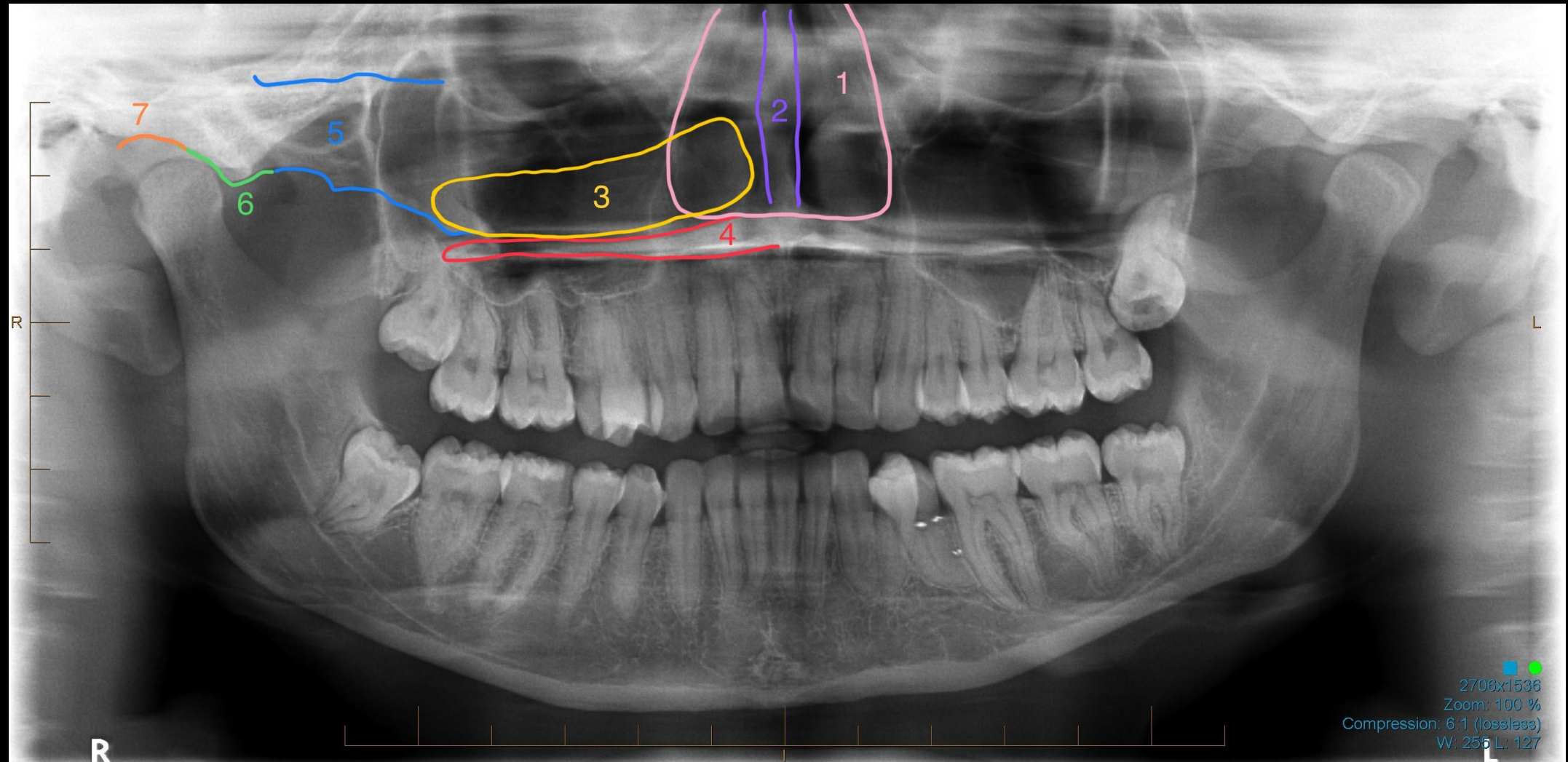

Case 6 – Peripheral Structures



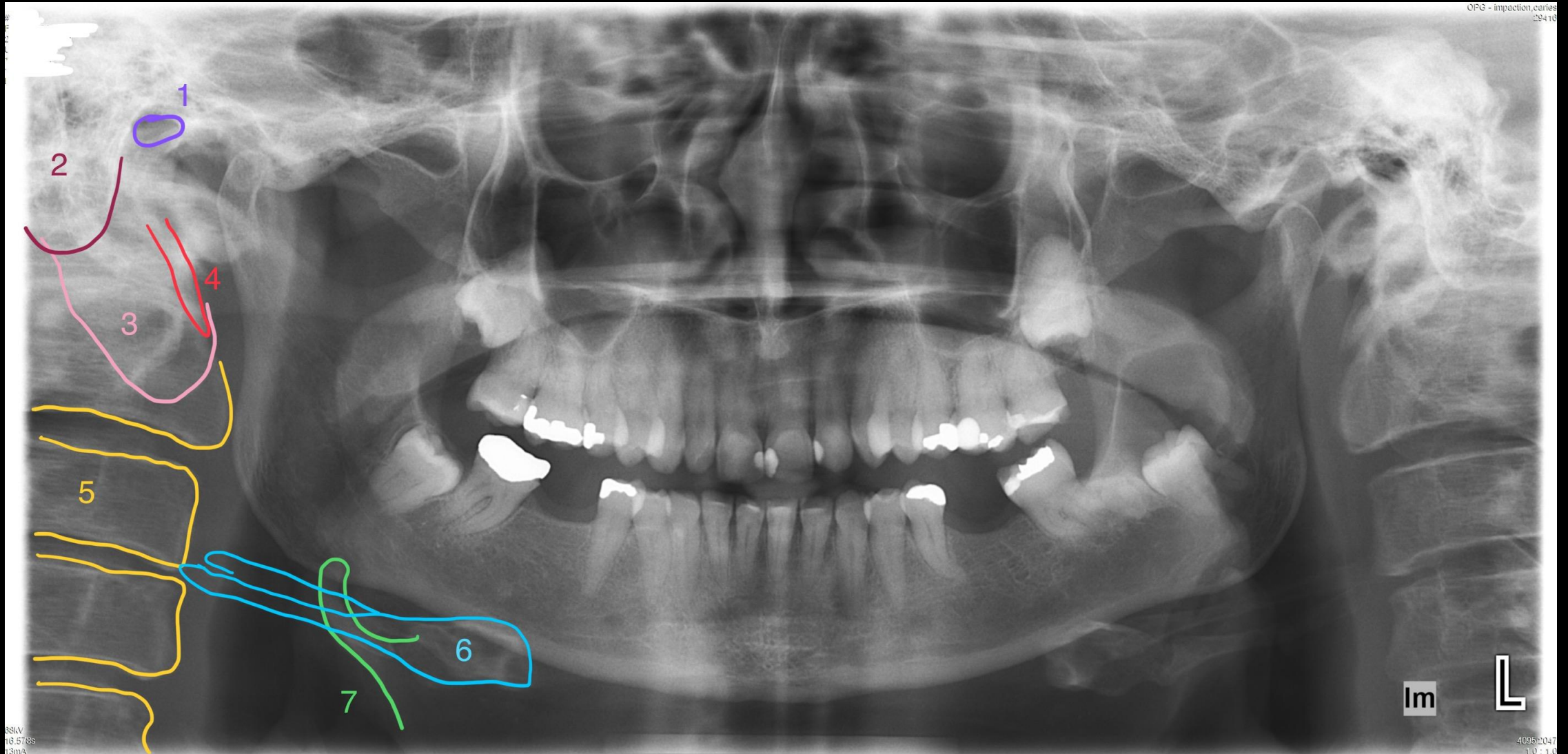

Case 7 – Soft Tissue Structures

#1

1



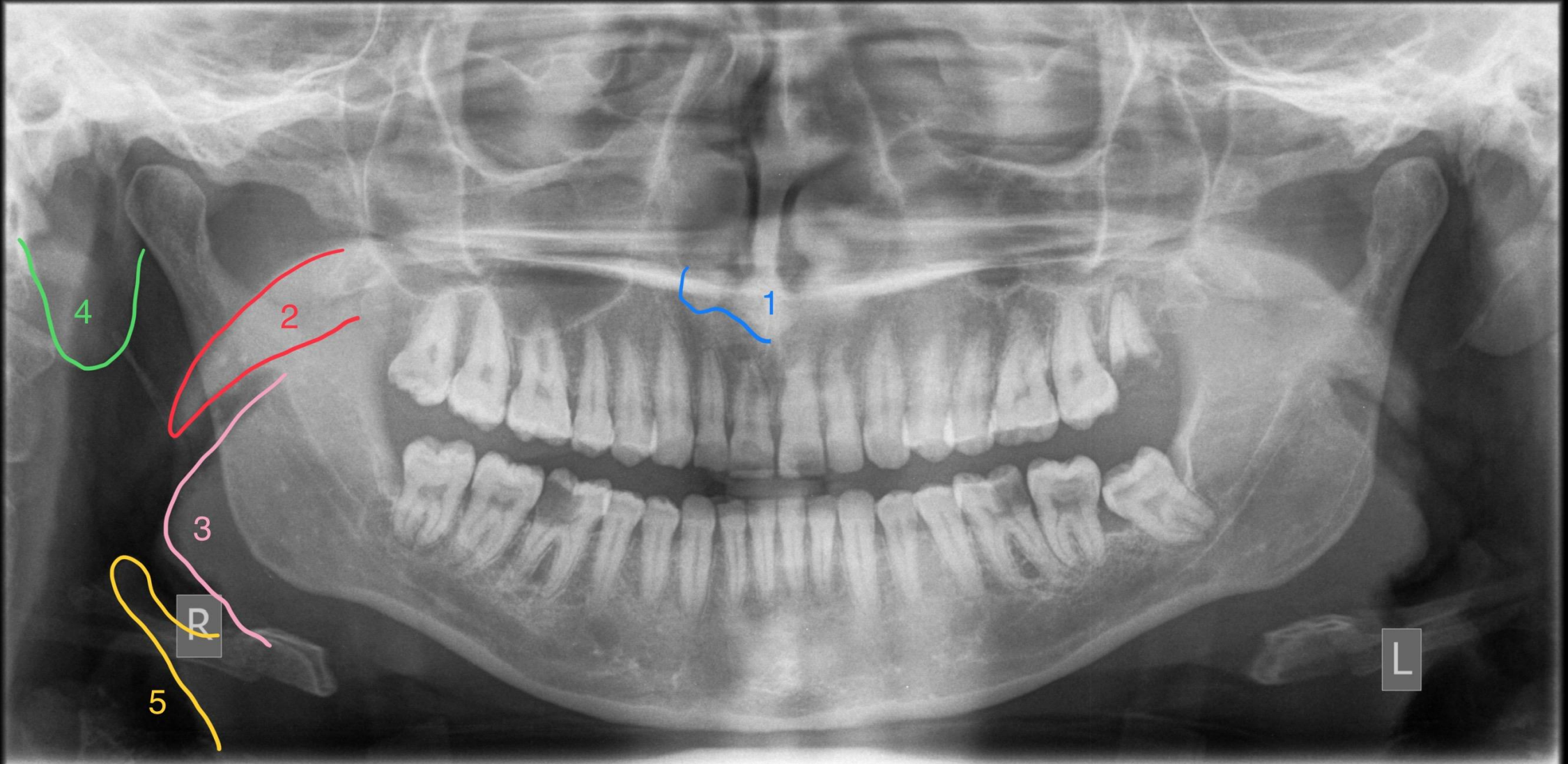

Case 8 – Shadows and Spaces

#1



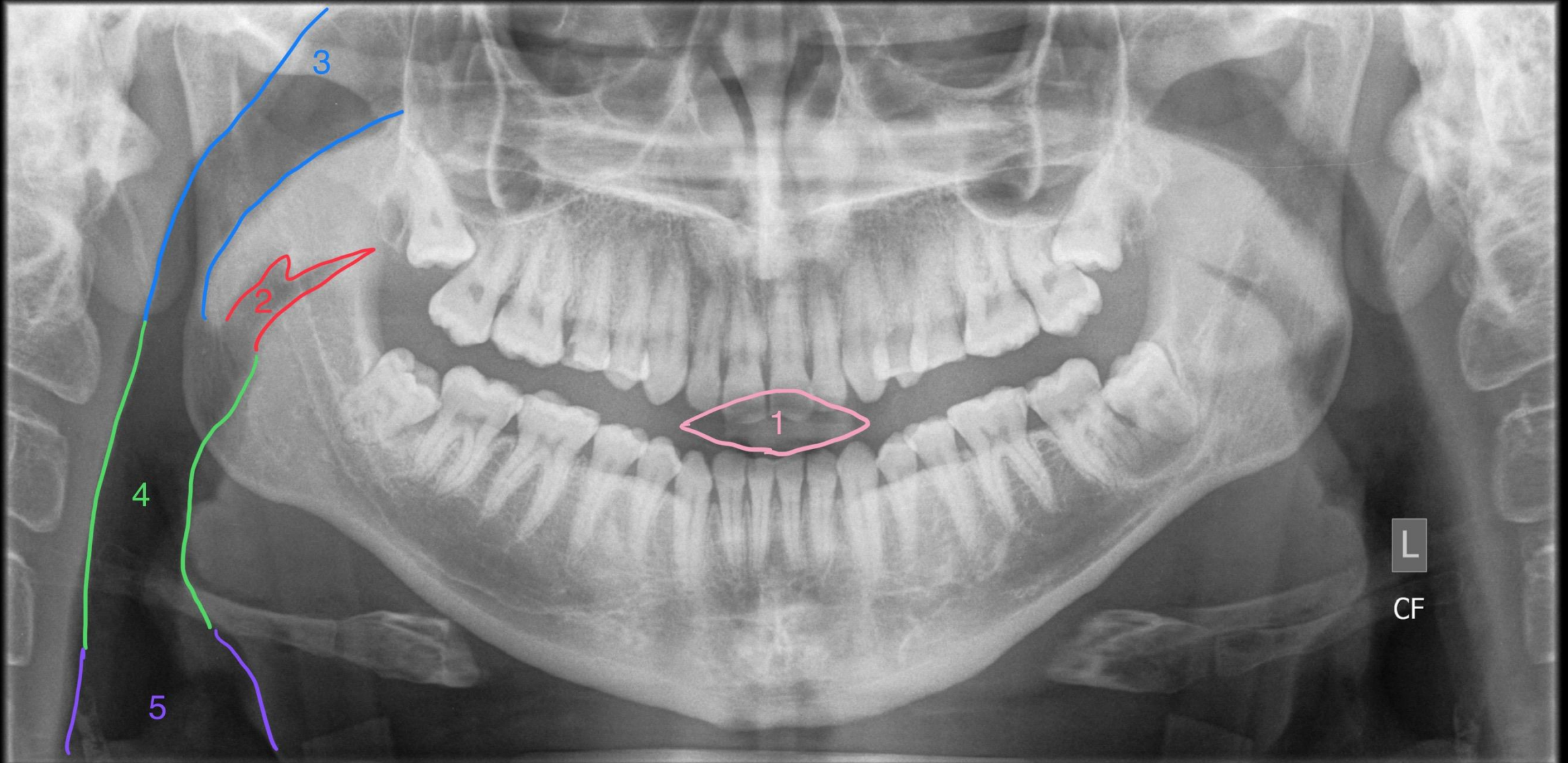

Case 9 – Identify all structures

#1



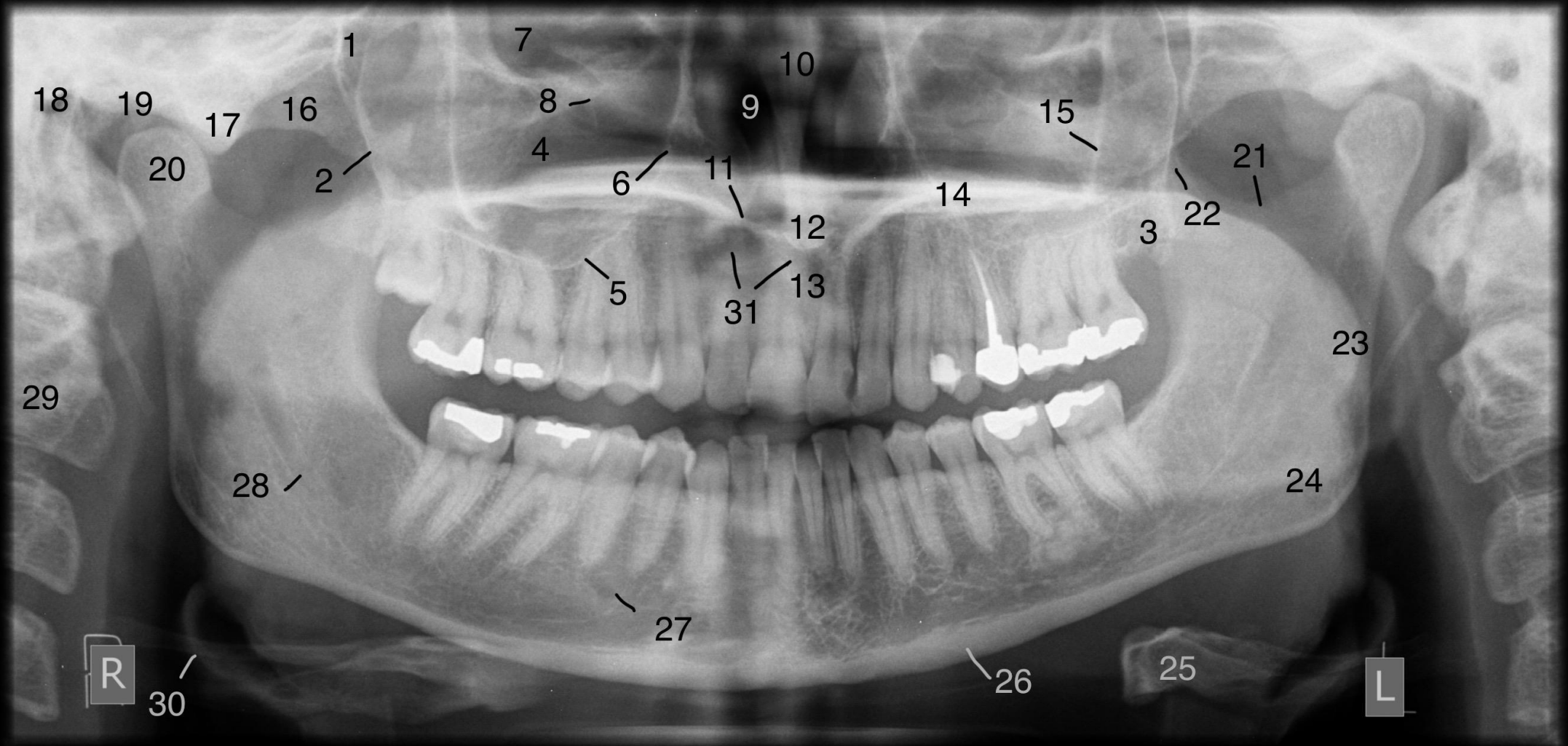

Case 10 – Identify all structures

